## When Syncope Can Kill

Sean Kivlehan September 2017



# What is your favorite chief complaint?

- A. Dizzy
- B. Dizzy
- C. Dizzy
- D. Dizzy

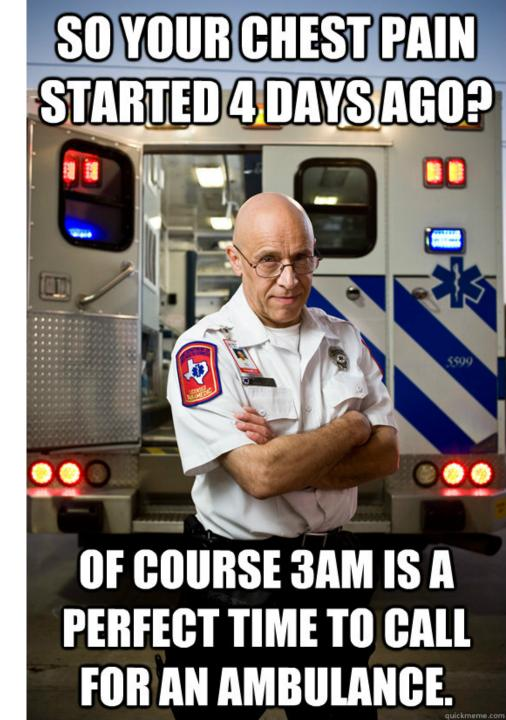

## 740,000 annual ED visits

## 35% Lifetime Incidence

Sun, B, Acad Emerg Med 2013

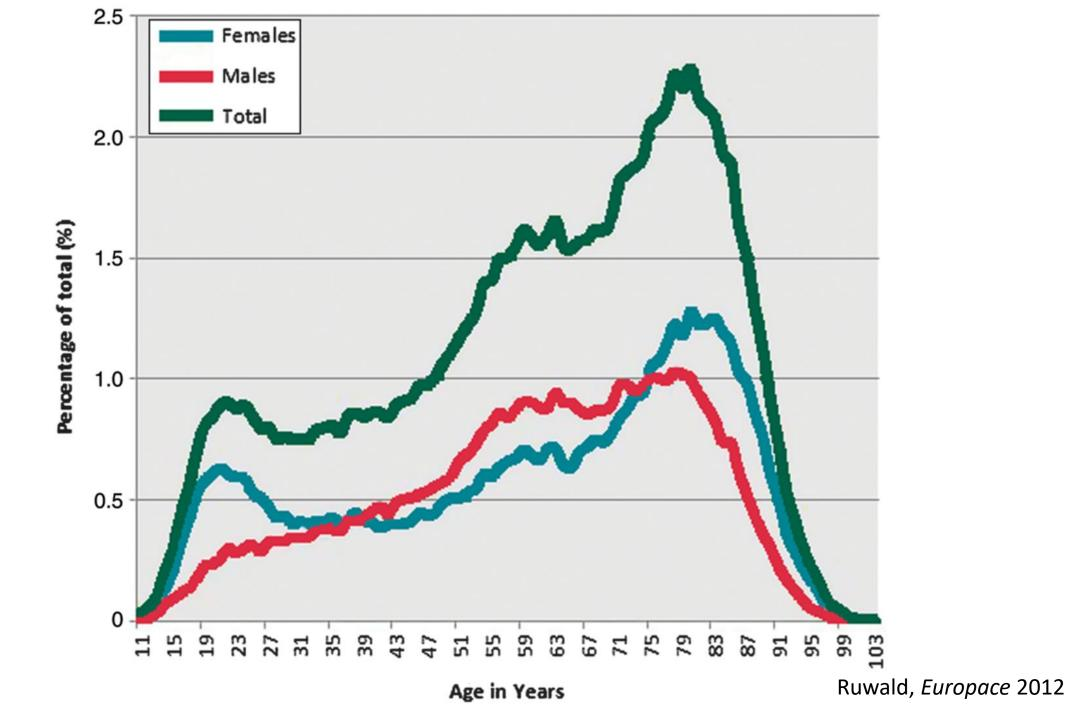

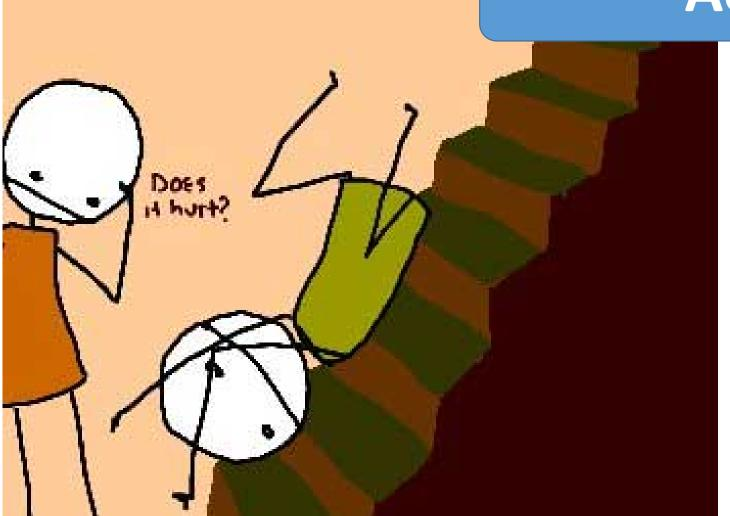

### **Acute Issues**

## ABC's & Trauma



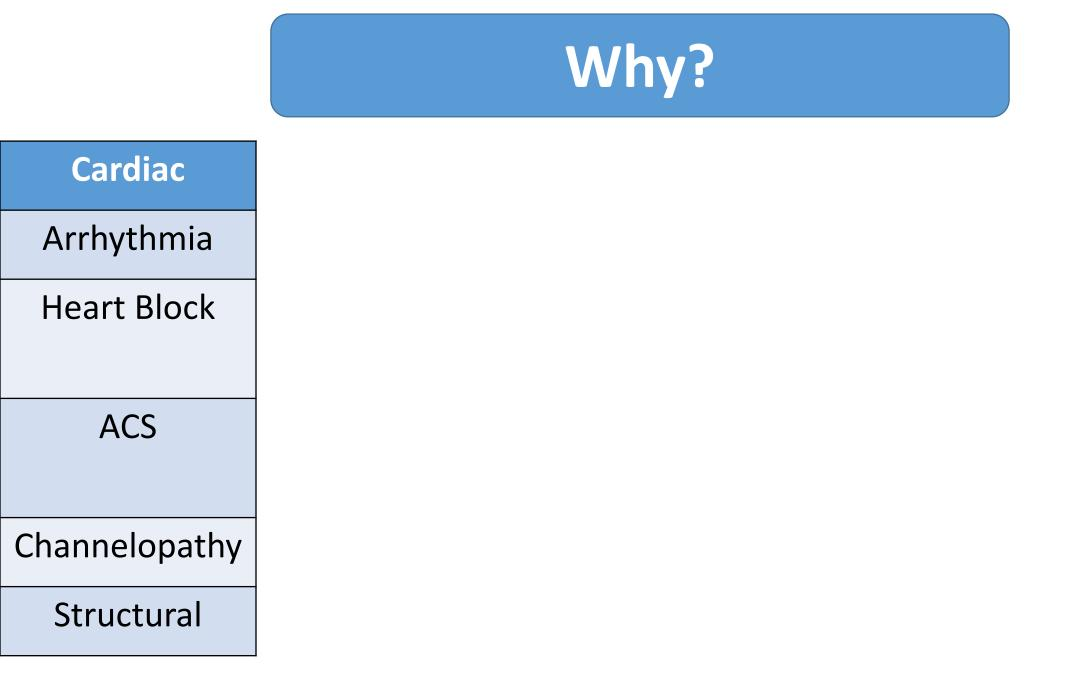



Cardiac	Neurologic
Arrhythmia	Seizure
Heart Block	Structural
ACS	Traumatic
Channelopathy	Psychological
Structural	



Cardiac	Neurologic	Neuro-mediated
Arrhythmia	Seizure	Vagal
Heart Block	Structural	Autonomic Instability
ACS	Traumatic	Situational
Channelopathy	Psychological	
Structural		



Cardiac	Neurologic	Neuro-mediated	Pharmacologic
Arrhythmia	Seizure	Vagal	Polypharmacy
Heart Block	Structural	Autonomic Instability	Overdose
ACS	Traumatic	Situational	HTN Adjustments
Channelopathy	Psychological		
Structural			

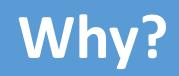

Cardiac	Neurologic	Neuro-mediated	Pharmacologic	Orthostatic
Arrhythmia	Seizure	Vagal	Polypharmacy	Trauma
Heart Block	Structural	Autonomic Instability	Overdose	GI Bleed
ACS	Traumatic	Situational	HTN Adjustments	Dehydration
Channelopathy	Psychological			Third Spacing
Structural				



## "I know what happened"

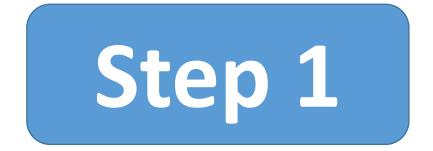

"I don't know what happened"

## Every question means something

Did he actually pass out  $\rightarrow$  Syncope vs Pre-Syncope For how long  $\rightarrow$  arrythmogenic vs structural or metabolic Did he hit the ground  $\rightarrow$  Head or neck trauma? What were the preceding symptoms  $\rightarrow$  Palpitations or aura or dizziness? How does he feel now  $\rightarrow$  postictal or dizzy? Bit lip or incontinent  $\rightarrow$  Seizures Seizure activity  $PMHx \rightarrow Predisposing factors$ 

## Quick Cases



# 16 y/o girl with recent fever, fatigue, and abdominal pain

- More Questions?
- More exam?

Ruptured spleen from Mono

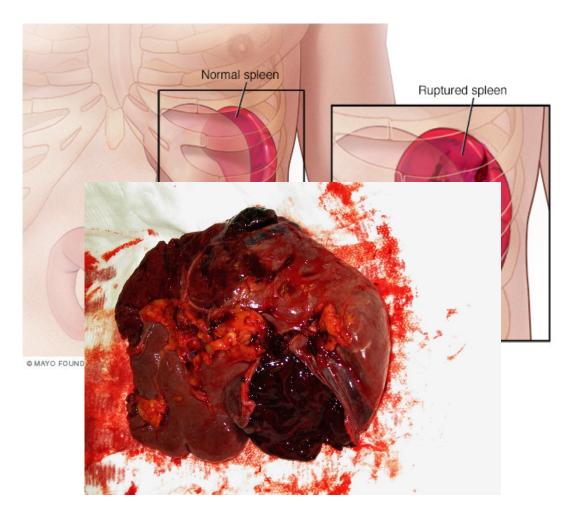

## 82 y/o male w/ frequent falls, passing out

- More Questions?
- More exam?

Chronic Subdural Hemorrhage from falls

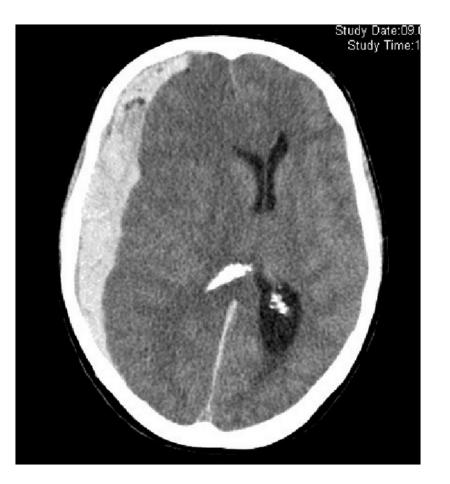

## 60 y/o female passed out and still feels weak

- More Questions?
- More exam?



Recently added 2 new antihypertensives

# 28 y/o male with syncope after MVC yesterday

- More Questions?
- More exam?

**Liver Laceration** 

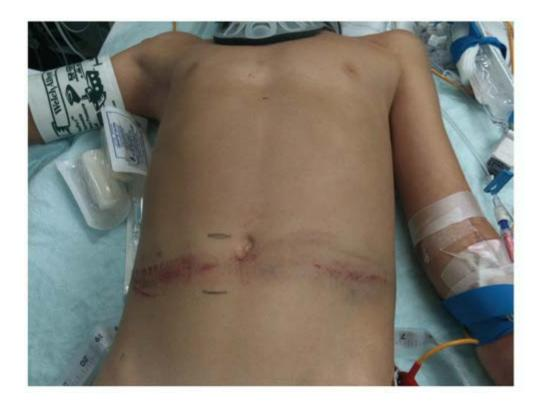

# 17 y/o female passed out with significant recent weight loss

- More Questions?
- More exam?



Hypokalemia after vomiting from bulemia

## 38 y/o female passed out

"I felt really dizzy and then blacked out. I almost passed out earlier this morning"

#### Follow up Q's?

- Palpitations
- Pregnancy
- Abdominal Pain
- Vaginal Bleeding
- Seizure hx

#### Normal pregnancy

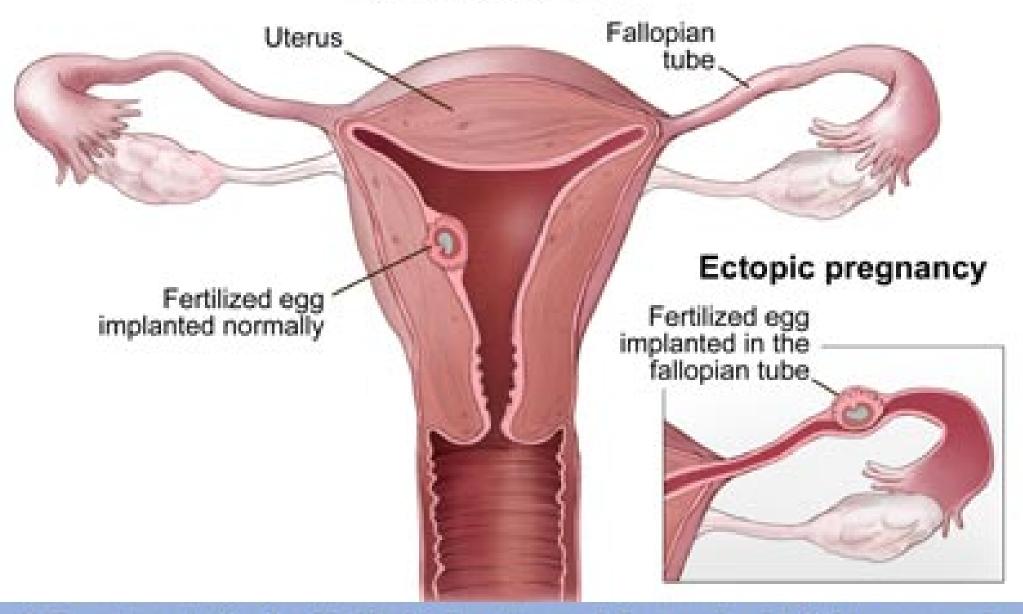

C Mayo Foundation for Medical Education and Research. All rights reserved.

### Some Stats

- 1 in 50 pregnancies are ectopic!
- Classic triad occurs <50% of time
  - Abdominal Pain
  - Amenorrhea
  - Vaginal Bleeding
- Syncope is presenting symptom ~20% of time



## 38 y/o female passed out

"I don't know what happened"

#### Move to bystanders

- If no bystanders -> Look for meds or bracelet
  - Anti-epileptics
  - Insulin
  - New meds anti HTN

Key exam findings?



#### **Supporting Evidence**

Seizure History

**Postictal Phase** 

**Bit Tongue** 

**Incontinent Urine** 

Aura

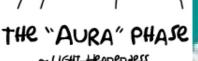

~ LIGHT-HRADEDAESS ~DIZZIAESS ~COAFUSIOA ~ HALLUCIAATIOAS

THE PHASES OF A "TONIC-CLONIC" SEIZURE

•105 PHASe ig Hijgkouijg ig Stops

THE-NEW-NORMAL.COM

### 68 y/o male passed out



#### But now he's awake

#### And feels fine

#### And wants to RMA

## The Vagal

Vasovagal Syncope → Emotional, Fatigue
Situational Syncope → Distended viscera (stomach, bladder)
Carotid Sinus Syncope → Tight neck

- 1. Abrupt withdrawal of sympathetic tone
- 2. Increase in parasympathetic tone
- 3. Rapid autocorrection



TIGHT COLLAR

"My heart was beating really fast and then I woke up on the floor"

- Assessment?
- Questions?
- Plan?

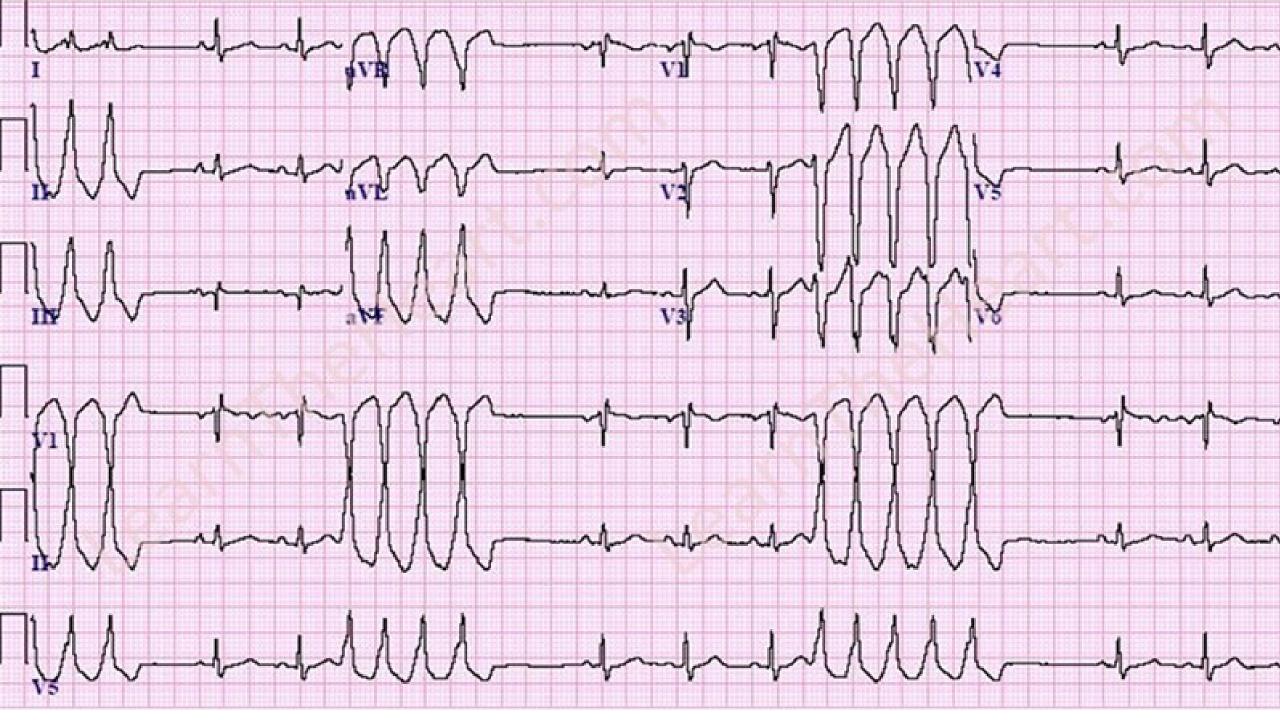

"I get really nervous sometimes and feel like I will pass out – I guess this time I did"

- Assessment?
- Questions?
- Plan?

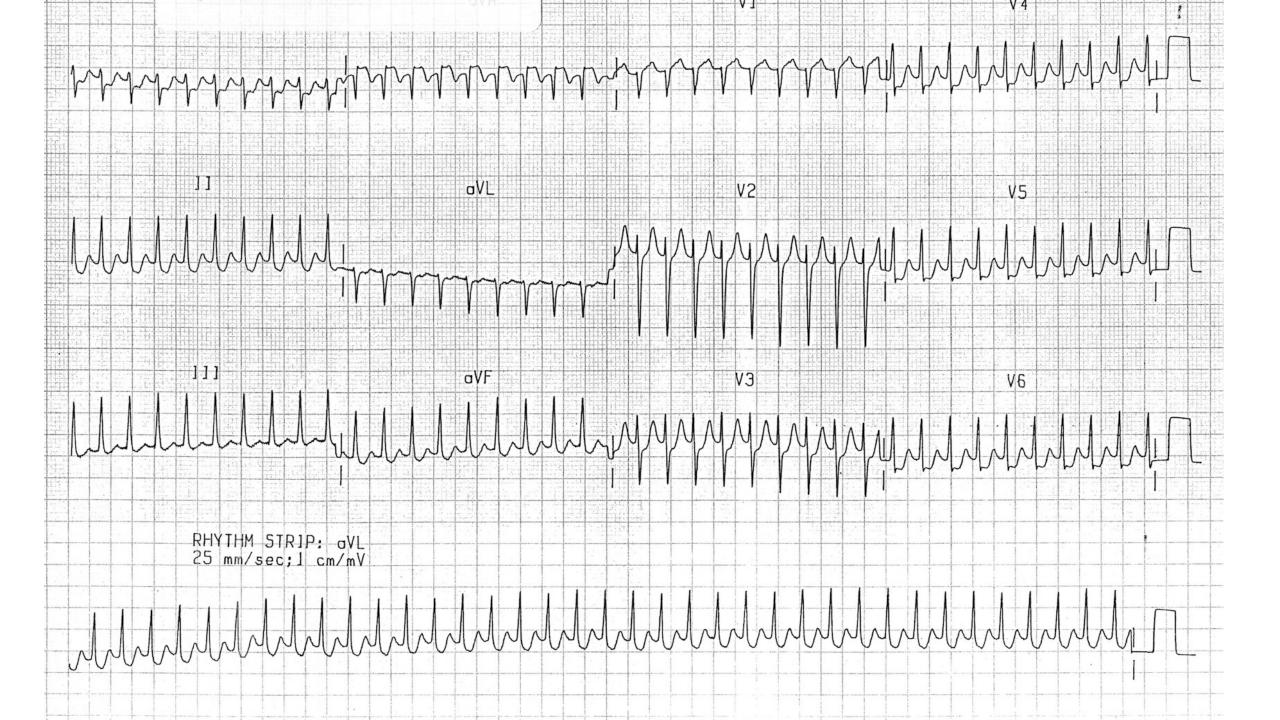

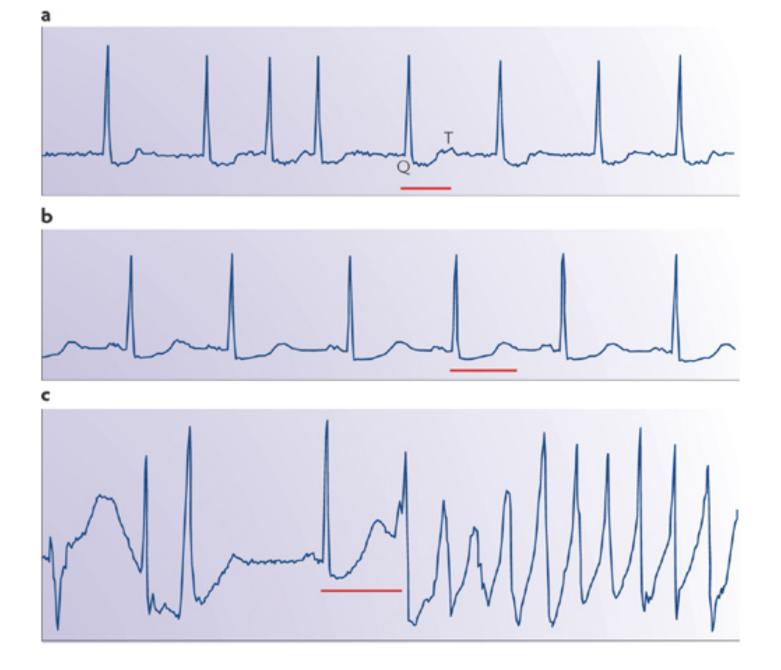

Nature Reviews | Drug Discovery

#### Need to catch it!

- Admit to hospital
- Telemetry, echo
- Holter monitor
- Zio Patch
- Loop recorder

#### **Once caught -> treat!**

• Ablation, meds, AICD

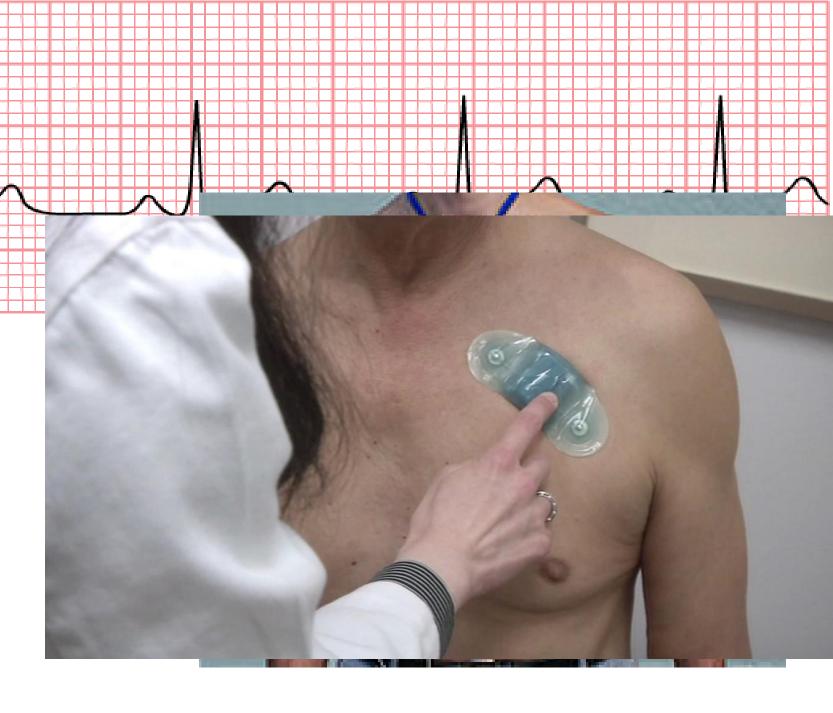

## Things To Remember

- Passing out is a LOT of things and SUPER common
- Cardiac issues are the most worrisome
- Minimum ECG & D-stick
- But there are many other causes
  - Hypovolemia from missed trauma
  - Ectopics
  - Electrolytes
  - Dehydration



smkivlehan@bwh.harvard.edu